

Fig. 1

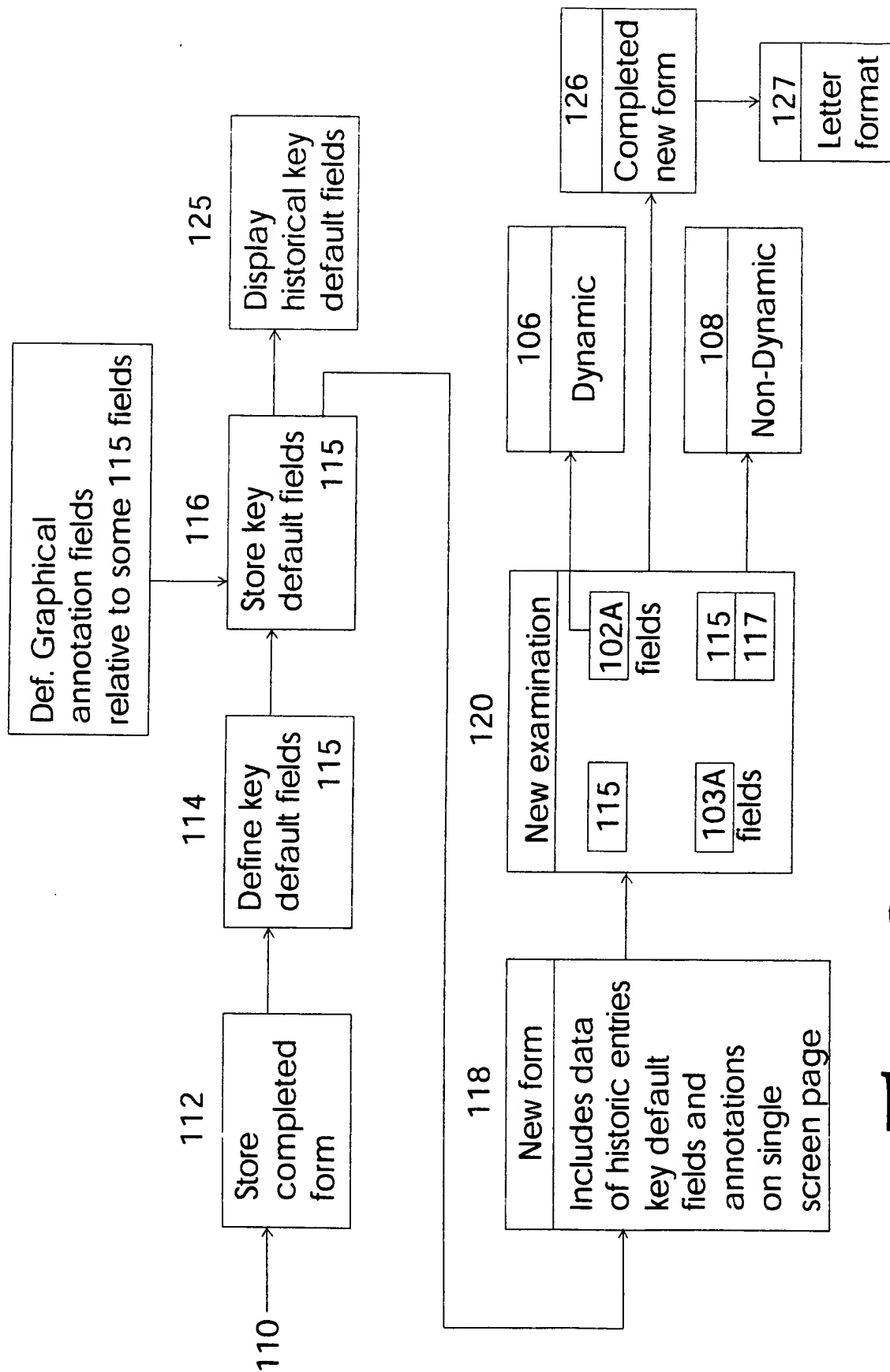

Fig. 2

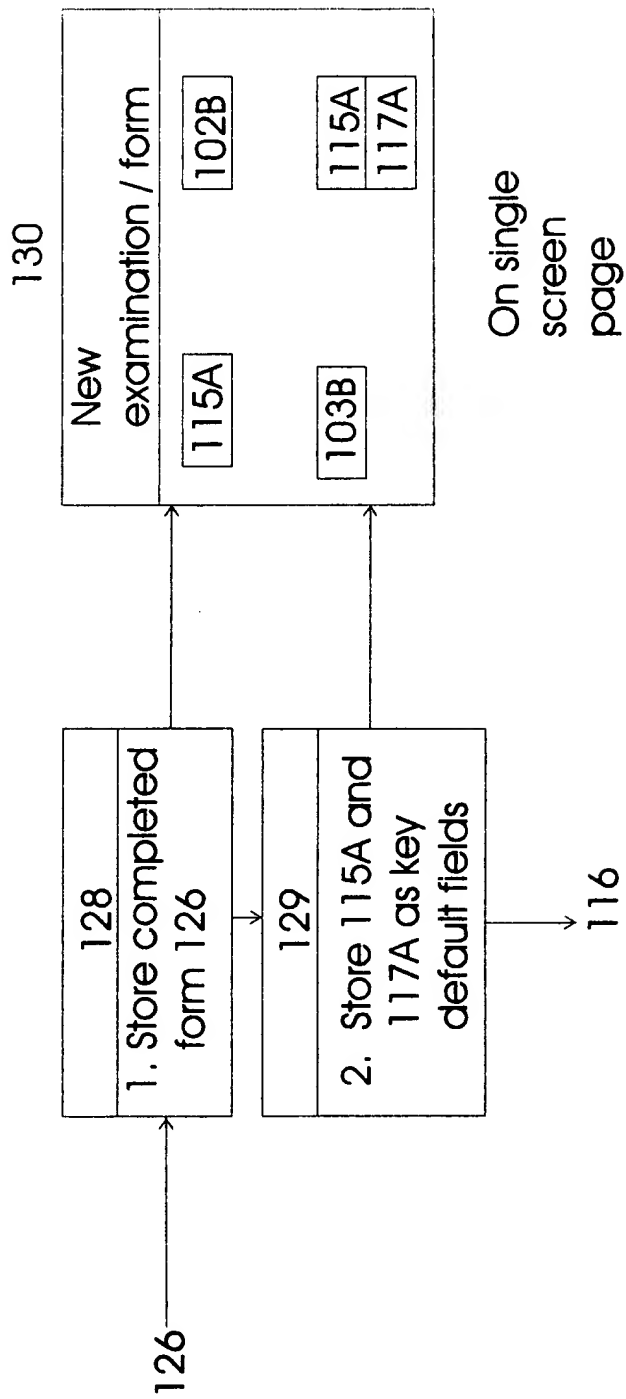

Fig. 3

202210-0645000

Smith, Bill 01/05/1958 01/04/1997 55		Glasses rechecked: OD 2 day C/O blurred vision reading made worse after several min. Blurred vision: OS 3 months which is intermittent detailed as moderate blurred vision reading made worse by dilation left eye same with Betagan 0.5% OS bid OS bid 4. Iopidine 0.5% OS bid OS.	
No past history of any medical disease. Patient does not relate any problems.		Oriented X 3, normal mood and affect.	
No significant history of disease.		Non smoker	
Full range of vision		Full range of vision	
Normal ocular adnexa Quiet without sign of inflammation. Clear. Deep and clear. Normal. Clear.		The disc has normal physiologic cupping. The posterior retina appears normal. The retinal vessels appear normal. Normal color and pigment pattern. Normal appearance without degeneration. Vitreous is clear.	
OD 11/05/98 OD 23/05/98 OD 24/05/98 OD 25/05/98		37.00 Blepharitis 36.20 Radial Dysplasia	

FIG. 4

101

102.1

102.2

103.1

103.2

101330 01/05/1998 01/04/1997		101330 01/05/1998 01/04/1997	
Still, Lee Apilin Novacaine ASA		Still, Lee Apilin Novacaine ASA	
CA OS since 1901. No past history of any medical disease.		CA OS since 1901. No past history of any medical disease.	
Patient does not relate any problems. No significant history of disease.		Patient does not relate any problems. No significant history of disease.	
Full range of vision Full range of vision		Full range of vision Full range of vision	
Normal ocular adnexa Normal ocular adnexa		Normal ocular adnexa Normal ocular adnexa	
Quiet without sign of inflammation. Clear.		Quiet without sign of inflammation. Clear.	
Deep and clear. Normal.		Deep and clear. Normal.	
Clear. Clear.		Clear. Clear.	
OD 11/05/98 01/07/22AM		OD 11/05/98 01/07/22AM	

3. 6. 1

102.1

102.2

103.1

103.2

[illegible]

101

[illegible]

103.2

FIG. 7

202210-03455000

Patient Information		Referral		History		Physical Examination		Laboratory		Immunization		Vital Signs		Other	
Name	DOB	Referral	Referral	Referral	Referral	Referral	Referral	Referral	Referral	Referral	Referral	Referral	Referral	Referral	Referral
SULL, Lee	05/11/1961	Gas Farm	Blue	125	136	1.50	1.50	1.25	1.25	1.25	1.25	1.25	1.25	1.25	1.25
Apilin Novacaine ASA															
CA: OS since 1961.															
No post history of any medical disease															
Patient does not relate any problems															
No significant history of disease.															
Normal ocular adnexa															
Quiet without sign of inflammation.															
Clear.															
Deep and clear.															
Normal.															
Clear.															
OD 1105 23 To OD 4405 24															
07-22AM															

102.1

103.1

103.2

FIG. 8

THE UNIVERSITY OF CHICAGO

Patient Name: Smith, Bill Date: 01/11/1973 Referring Physician: Dr. [illegible]		Medical Evaluation of Eye:	
Presenting Complaint: No current allergies History of Eye Disease: No past ocular history of any disease. Systemic History: No past history of any medical condition. Social History: Smoking: [illegible] Alcohol: [illegible] Patient does not relate any problems. No significant history of disease.		Visual Acuity: OD: [illegible] OS: [illegible] Color Vision: [illegible] Visual Fields: [illegible] Intraocular Pressure: [illegible] Gonioscopy: [illegible] Slit Lamp: [illegible] Fundus: [illegible] Contact Lens: [illegible] Other: [illegible]	
Diagnosis: PERRLA ICD-9: PERRLA		Treatment: [illegible] Medication: [illegible] Surgery: [illegible] Other: [illegible]	
Prognosis: [illegible] Follow-up: [illegible]		Comments: [illegible]	

51

101